



1/68 S/F Sunder Vihar, New Delhi – 110087  
[www.divyamedicare.org](http://www.divyamedicare.org)



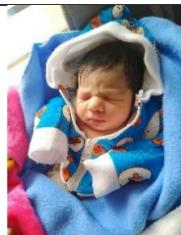

## ***Beneficiary Form***

Name: BABY OF MANDEEP KAUR

Age: 14 Days

Sex: FEMALE

DATE: 14-02-2025

**Brief details about the Beneficiary:** Baby of Mandeep Kaur 14 days old girl suffering from Congenital Heart Defect, Large Perimembranous VSD, Interrupted Aortic Arch. She needs early CT Pulmonary Angio Followed by VSD Closure+Arch Repair open heart surgery to save her life. There are 4 members in the family and father is the only earning member. He works as a farmer. His monthly income is Rs 12,000 /-. The treatment is going to be in Fortis Escort Hospital, under the supervision of Dr. Neeraj Awasthy, MD, FNB Director Pediatric Cardiology. The total estimate is Rs.5,00,000 /- for the surgery. Her family is not in a position to bear the expenses of her treatment.

## About the Family:

Father's Name	Mr. Gurpreet	Age	30	Edu	12 <sup>th</sup>	Occupation	Farmer
Mother's Name	Mrs. Mandeep Kaur	Age	24	Edu	12 <sup>th</sup>	Occupation	Housewife
Family Member's	4 Members		No. of Children's		1	No. of school going	1
Earning Member's	1		Monthly Income		12,000/- per month	Belongs to	Rajasthan

## Medical Treatment

Hospital/Institution Name:	Fortis Escort Hospital
Address:	Okhla Road, New Delhi- 110025
Diagnosis:	Congenital Heart Defect, Large Perimembranous VSD, Interrupted Aortic Arch
Treatment Required:	CT Pulmonary Angio Followed by VSD Closure+Arch Repair open heart surgery
Reg No:	
Total (approx.) Treatment/Surgery	5,00,000/- RS

Reason for which sponsorship required: **Surgery:** **Treatment:**

**Declaration:**

<p>I hereby declare that the information given above is true and I am not in position to afford expenditure expenses.</p>	
<p><i>Gurpreet</i></p>	  <p>Dr. NEERAJ AWASTHY  MD, FNB (Pediatric Cardiology)  Director-Pediatric &amp; Congenital Heart Disease  DMC No. 6126  Fortis Escorts Heart Institute  Okhla Road, New Delhi-110065</p>

**Signature of Parents/ Guardian**

### Authorized Signatory

**Diva Medicare Foundation is Registered Trust**  
Donation to Diva Medicare Foundation is eligible for deduction under Section 80 G of the Income Tax Act, 1961.

14/02/2025

To

Diya Medicare Foundation  
New Delhi

Dear Sir/Madam

This is to Certify that Baby Of Mandeep Kaur 14 Days old female, is Suffering from congenital heart defect, Large Perimembranous VSD, Interrupted Aortic Arch. She need Early CT Pulmonary Anglo Followed by VSD Closure + Arch Repair open heart surgery.

The estimate cost of this surgery is 5 Lakh ( Five Lakh).

The family requires finance assistance from Diya Medicare Foundation for Rs.500000/- (Five Lakh). Kindly help them in all possible way.

  
DR. NEERAJ AWASTHY  
MD, FNB

Director Pediatric Cardiology  
Fortis escort Okhla Delhi

Dr. NEERAJ AWASTHY  
MD, FNB (Paediatric Cardiology)  
Director-Paediatric & Congenital Heart Disease  
DMC No. 6125  
Fortis Escorts Heart Institute  
Okhla Road, New Delhi-110025





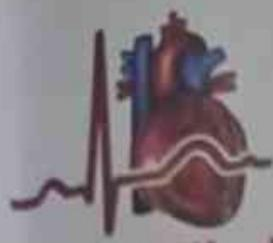

**DR. SAHIL JINDAL**  
M.D., D.M. Cardiology (Mumbai)  
Interventional Cardiologist

**JINDAL HEART & SUPER SPECIALITY HOSPITAL**  
A UNIT OF :

**Jindal E.N.T. Hospital & Medical Research Centre**  
4-E-1 Jawahar Nagar Main Road, Housing Board Chowk, Sri Ganganagar  
Ph: 0154-2460235, 2460435, Email: jindalenthospital@gmail.com

**ECHO CARDIOGRAPHY WITH COLOR DOPPLER STUDY REPORT**

Name : B/O: MANDEEP

Age: 13 DAYS / F

Date: 10/02/2025

Viscero atrial Situs Solitus

IVC, SVC → RA

3 Pulmonary Veins → LA

2 Atria - LAVO PRESENT

IAS-PFO WITH BIDIRECTIONAL SHUNT

AV Concordance

2 A V Valves- normal

2 Ventricles -NORMAL (L - RVI+)

IVS- LARGE PERIMEMBRANOUS VSD WITH BIDIRECTIONAL SHUNT WITH LEFT TO  
RIGHT SHUNT

Normal Biventricular function

VA CONCORDANCE

Normally Related Great Arteries

Aortic & pulmonary valve normal

MPA & Branches: NORMAL

Left Sided Aortic Arch

PDA- NO PDA

SEVERE PAH

?? PSG IN DTA -70MMHG



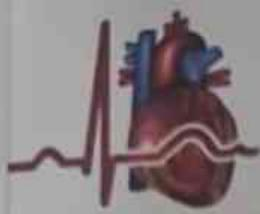

**JINDAL HEART & SUPER SPECIALITY HOSPITAL**

A UNIT OF :

**Jindal E.N.T. Hospital & Medical Research Centre**

4-E-1 Jawahar Nagar Main Road, Housing Board Chowk, Sri Ganganagar  
Ph. 0154-2460235, 2460435, Email: jindalenthospital@gmail.com

**DR. SAHIL JINDAL**

M.D., D.M. Cardiology (Mumbai)  
Interventional Cardiologist

- **FINAL IMPRESSION:**

- **CHS-SDS**

- **CONGENITAL ACYANOTIC HEART DISEASE**

- **LARGE PERIMEMBRANOUS VSD WITH BIDIRECTIONAL SHUNT WITH LEFT TO RIGHT SHUNT**

- **E/O RVH**

- **? SEVERE PAH**

**? PSG- IN DTA 70MMHG>> PERIPHERAL PULMONARY STENOSIS**

- **NORMAL BIVENTRICULAR FUNCTION**

Arteries  
CVTS absent  
- UU/UU - BP  
Lspur

*fmdeem*  
**DR. SAHIL JINDAL**  
**MD.DM. (CARDIOLOGY)**  
**INTERVENTIONAL CARDIOLOGIST**